

Journal of Advances in Medicine and Medical Research

34(23): 496-502, 2022; Article no.JAMMR.94422 ISSN: 2456-8899 (Past name: British Journal of Medicine and Medical Research, Past ISSN: 2231-0614, NLM ID: 101570965)

Evaluation of Holmium (YAG)-Laser Transuretheral En bloc Resection in Patients with Primary Non-muscle Invasive Bladder Cancer

George Habib Younan Habib ^{a*}, Mohammed Osama Abo-Farha ^a, Mohamed Hassan Radwan ^a and Mohamed Ahmed Elbendary ^a

^a Urology Department, Faculty of Medicine, Tanta University, Tanta, Egypt.

Authors' contributions

This work was carried out in collaboration among all authors. All authors read and approved the final manuscript.

Article Information

DOI: 10.9734/JAMMR/2022/v34i234886

Open Peer Review History:

This journal follows the Advanced Open Peer Review policy. Identity of the Reviewers, Editor(s) and additional Reviewers, peer review comments, different versions of the manuscript, comments of the editors, etc are available here: https://www.sdiarticle5.com/review-history/94422

Original Research Article

Received 02 September 2022 Accepted 06 December 2022 Published 06 December 2022

ABSTRACT

Background: TURBT is the gold standard treatment for NMIBC. Lasers have been introduced as a minimally invasive option to decrease complication. Holmium and the 2-µm laser TURBT are the most frequently applied lasers in TURBT.

The aim of this work was to evaluate Holmium Laser en bloc transurethral resection of bladder tumor (eTURBT) technique in resection of a primary bladder mass in terms of efficacy (Complete resection of the mass, histopathological staging and grading) and safety (operation time, blood loss, bladder perforation) and oncological outcomes (recurrence and progression).

Methods: This pilot study included 40 patients with primary bladder mass scheduled for endourological staging procedure with primary solitary mass does not exceed 3 cm in largest dimension and two masses each of them isn't more than 2 cm in maximum diameter. Resection was done enbloc by karl storz 26fr resctoscope and using VersaPulse holmium(YAG) laser by lumenis.

Results: Operative time had a mean \pm SD of (37.01 \pm 5.50) min. The average enucleation time had a mean \pm SD of (23.11 \pm 6.26) min. blood loss had a mean \pm SD of (0.3 \pm 0.57). There was no need for blood transfusion at all. Bladder perforation occurred in only one case. Obturator jerk did not occur at all. Postoperative irrigation was indicated in only five cases (12.5%) with a mean \pm SD was (1.21 \pm 3.32) hours. Postoperative urethral catheter time had mean \pm SD was (28.38 \pm 9.22) hours.

Postoperative hospital stay ranged between 1-3 day. In histopathological examination, All included cases revealed TCC, low grade in 19 patients (47.5%) and high grade in 21 patients (52.5%). All specimens contained bladder detrusor muscle, the pathological staging was pTa in 14 patients (35%), pT1 in 22 patients (55%) and pT2a in 4 patients (10%).

Conclusions: Holmium laser transurethral en-bloc TURBT is an effective, feasible, and safe procedure for managing NMIBC, as it preserves the entire lamina propria and detrusor muscle in well-intact specimens which lowers recurrence and progression and decreases the need for a second look TURBT.

Keywords: Holmium (YAG)-Laser transuretheral en bloc resection; non-muscle invasive bladder cancer.

1. INTRODUCTION

Bladder cancer is the second most common cancer in Egyptian males after HCC and third most common cancer in Egyptian females [1-3].

TURBT has been yet the gold standard for the treatment of NMIBC [3]. However, the main disadvantages of TURBT include thermal damage of the adjacent tissue and piecemeal resection of the tumor, followed by the risk of recurrence and difficulties in accurate pathological evaluation of the tumor stage [4.5]. It has been proven that the presence of detrusor muscle is crucial for the quality and completeness of resection. While the absence of detrusor muscle in the specimen is associated with a significantly high risk of residual disease, tumor understaging, and early recurrence [6].

In contrary to the conventional TURBT technique, en bloc resection is based on the established oncological principle of dissecting through normal tissue representing a promising technique of NMIBC resection in the manner of "sculpting and resecting" instead of the conventional technique of " incising and scattering" [5,7-9].

The advantages of en bloc resection are the ability to provide an intact tissue specimen for accurate pathological evaluation, low risk of scattering malignant cells, and minimum bleeding during resection [8].

Laser has been proved to be safe, effective and minimally invasive for NMIBC. Holmium and the 2- μ m laser TURBT are the most frequently applied treatments for NMIBC, and these treatments result in satisfactory outcomes [10-12].

The aim of this work was to evaluate Holmium Laser en block transurethral resection of bladder tumor (eTURBT) technique in resection of a primary bladder mass in terms of efficacy (Complete resection of the mass, histopathological staging and grading) and safety (operation time, blood loss, bladder perforation) and oncological outcomes (recurrence and progression).

2. PATIENTS AND METHODS

This pilot study included 40 patients with primary bladder mass scheduled for endourological staging procedure with solitary mass does not exceed 3 cm in largest dimension and two masses each of them isn't more than 2 cm in maximum diameter.

Exclusion criteria were masses more than 3 cm in size, multiple masses, (more than 2 masses each of them > 2cm), recurrent masses, patients with suspected difficult en-bloc resection or tumor stage \ge T2.

All patients were subjected to complete history taking, physical examination (DRE), laboratory investigations including urine analysis, complete blood picture, renal function tests, liver function profile tests, bleeding and fasting and blood postprandial sugar, radiological investigations including ultrasonography and CT abdomen and pelvis with IV contrast), urine cytology and cystoscopy. Second look cystoscopy was carried out four weeks after initial resection if indicated ⁽¹³⁷⁾⁽¹⁴³⁾. Follow up by ultrasound, urine cytology and cystoscopy according to EUA guidelines.

2.1 Operative Steps

Patient was placed in the lithotomy position, after spinal anaesthesia was administered. After cystoscopic assessment, tumour resection was performed routinely with a semifilled bladder (200 - 300 mL of irrigation fluid "normal saline 0.9 %"). Resection is performed using the Storz A 26 Fr continuous irrigation resectoscope with a laser bridge with the laser fiber (supported or not by a double-J pusher) connected to the versapulse PowerSuite (Lumenis) Laser with power and frequence set at 0.6 to 1.2 joules, 8-10 hz respectively.

2.2 Mass Resection

The bladder tumour was first identified, followed by a circumferential incision of macroscopically normal mucosa about 0.5-1.0 cm away from the tumour base using using Holmium-Yag laser with blocking blood vessels entering the tumor before resection to reduce intraoperative hemorrhage. Laser fiber was put close to bladder wall; the bladder mucosa was cut in a "flash-firing" fashion. When the deep muscle layer was reached the fiber was moved forward along the muscle layer with the base of the tumor lifted and pushed away step by step, the resection proceeds toward the deep muscle layer. Thus, the target tumor tissue including detrusor muscle layers was dissected out after several rounds of the current incision and the tumor was resected in one piece. The incision depth could be controlled by the amount of pressure applied to the bladder wall and the time of cutting. During cutting, vessels were bleeding coagulated simultaneously, keeping a clear vision of the field. Bladder biopsy was taken from tumor bed after complete resection of the mass.

2.3 Specimen Retrieval

Resected specimen was grasped with the loop electrode or coldpunsh forceps and retrieved out through the resectoscope sheath. Tumour specimen was preserved in formalin solution and sent for histopathological examination. Papillae lined with layers of malignant urothelial epithelium. No invasion of lamina propria or included muscle bundles. Bilharzial calcified ova are seen imbedded within muscle bundles.

2.4 Postoperative Management

All patients were catheterized after confirming the absence of haemorrhage using a 22 Fr triple way catheter. If needed, continuous saline irrigation was performed and stopped once clear output was obtained. All Patients received a single dose of (40 mg Mitomycin C in 40 ml saline) immediately postoperative or within 6 hours after surgery except in cases of frank haematuria or suspected perforations.

2.5 Statistical Analysis

Statistical analysis was done by SPSS v26 (IBM Inc., Chicago, IL, USA). Quantitative variables were presented as mean and standard deviation (SD). Qualitative variables were presented as frequency and percentage (%).

3. RESULTS AND DISCUSSION

All procedures were done using holmium laser and all were successfully completed. The mean tumour diameter was 29.8 mm, they were located most commonly on the lateral wall in 25 of 40 (62.5 %). The average operative time was 37 min, the average enucleation time was 23 min. there were no obturator nerve reflex in all cases, bladder perforation occurred in only one case. Haemoglobin drop ranged between 0-1 gm/dL with a mean was 0.3 gm/dL and there was no need for blood transfusion at all. The mean irrigation time in our study is 1.2 hours while the mean catheterization time was 28.3 hours. The mean hospital stay was 2.3 days. Pathologically, detrusor muscle was present in 100% of specimens.

The most commonly used laser parameters for Holmium laser en bloc resection is 1-2 J at 20-40Hz. Maheshwari et al. [13] used Holmium(YAG) laser in a setting of 1-2J at 40-50 Hz. While Hashem et al. [14] used it in a setting of 1-2J at 10-15HZ. Kramer et al. [7] used it in a setting of 1-2J at 15-30HZ. In our study we used holmium "VersaPulse YAG laser bv PowerSuite (Lumenis)" in a setting of 1-1.5J at 10-12Hz bv 550-micron fiber. We used a similar power but a less frequency compared to other studies for simultaneous control of bleeders and better vision.

For specimen extraction we used loop electrode or cold-punsh forceps for extraction of specicmen through resectoscope sheath. In one patient in our study, we used the nephroscope with its forceps for the extraction of a large tumour that exceeded 3*3 cm after failure of its extraction by resectoscopic instruments as it was difficult and consuming. Different methods of time extraction were used as in another studies such as ellik [13], loop electrode [14] or specimen retrieval bag [7] All these studies included only tumours equal to or less than 4 cm in maximum diameter.

| | | | N =40 | |
|------------------|-------------------------|--------|--------------|--|
| Demographic data | Sex | Male | 33 (82.5 %) | |
| | | Female | 7 (17.5 %) | |
| | Age (years) | | 66.15 ± 8.28 | |
| | Lifestyle | Rural | 21 (52.5%) | |
| | - | Urban | 19 (47.5%) | |
| Medical history | Hypertension | | 21 (52.5%) | |
| | Diabetes Mellitus | | 18 (45%) | |
| | Chronic liver disease | | 7 (17.5 %) | |
| | Hepatitis C | | 25 (62.5%) | |
| Risk factors | History of Bilharziasis | | 9 (22.5%) | |
| | Smoking | | 32 (80%) | |
| | Active smoker | | 19 (47.5 %) | |
| | Ex-smoker | | 13 (32.5%) | |

Table 1. Distribution of the studied cases according to demographic data, medical history and risk factors

Data are presented as mean \pm SD or frequency (%)

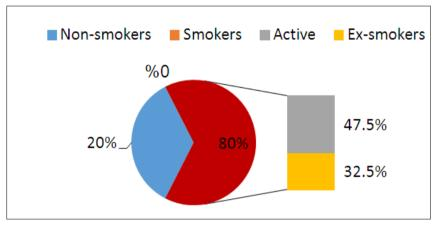

Fig. 1. Smoking

Table 2. Distribution of the studied cases according to preoperative data

| | | N =40 |
|--------------------|----------------------------|--------------|
| Tumour location | Lateral | 25 (62.5%) |
| | Posterior | 11 (27.5%) |
| | Trigone | 4 (10%) |
| Tumour number | Solitary | 38 (95%) |
| | Multiple | 2 (5%) |
| Tumour diameter (m | m) | 29.79 ± 10.1 |
| | Data are presented as mean | |

Data are presented as mean ± SD or frequency (%)

Table 1. Distribution of the studied cases according to intraoperative data and intraoperative complications

| | | N =40 |
|---------------------|--|--------------|
| Intraoperative data | Operative time (min) | 37.01 ± 5.50 |
| | Enucleation time (min) | 23.11 ± 6.26 |
| Intraoperative | Obturator nerve reflex | 0 (0%) |
| complications | Bladder perforation | 1 (2.5%) |
| | Blood loss (Hb drop=gm/dl) | 0.3 ± 0.57 |
| | Data are presented as mean + SD or fre | equency (%) |

Data are presented as mean \pm SD or frequency (%)

Habib et al.; JAMMR, 34(23): 496-502, 2022; Article no.JAMMR.94422

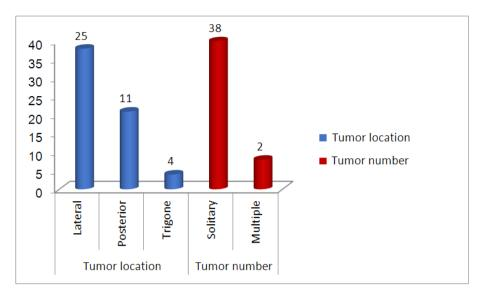

Fig. 2. Studied cases showing Tumor location and number

| Table 2. Distribution of the studied cases accordin | g to | postoperative data |
|---|------|--------------------|
|---|------|--------------------|

| | | N =40 |
|--------------------|----------------------------|--------------|
| Postoperative data | Irrigation time (hrs) | 1.21 ± 3.32 |
| | Catheter time (hrs) | 28.38 ± 9.22 |
| | Hospital stay (day) | 2.30 ± 0.53 |
| | Data and unserviced as use | 25 |

Data are presented as mean \pm SD

Table 3. Distribution of the studied cases according to histopathological classification

| | | N =40 | |
|----------------------|-----------------|------------|--|
| Histological grading | Low grade (1-2) | 19 (47.5%) | |
| of TCC | High grade (3) | 21 (52.5) | |
| Histopathological | рТа | 14 (35%) | |
| staging | pT1 | 22 (55%) | |
| | pT2a | 4 (10%) | |

Data are presented as frequency (%)

In the present study the average operative time was 37 min, and the average enucleation time was 23 min. These findings are comparable to findings in other studies [13,14] where the mean operative time was 38.9 min, the mean enucleation time was 30 min., and in another study the mean operative time was 40.9 min, the mean enucleation time was 34 min.

As expected, there were no obturator nerve reflex in all cases in our study. Similarly In other studies there was also no obturator nerve reflex in all cases [7,13,14]. This is mainly due to low power usage and low penetration depth of Holmium(YAG) laser.

Bladder perforation occurred in only 1 of 40 patients (0.025%) in our study. In other studies,

there were no bladder perforation at all [7,13,14]. We have only one case of bladder perforation that was detected intraoperatively by severe abdominal distension, pain, tachypnea and tachycardia, although there was not any visible perforation by cystoscopy, but due to high suspicion of intraperitoneal leak, the case was managed by drain replacement. Later, on examining our instruments we found blockage of the outflow channel of the resectoscope sheath which may explain bladder overdistension and bladder perforation that occurred unnoticed as increased intravesical pressure lasted the whole procedure. Bladder perforation was caused by such increase in intravesical pressure rather than the resection itself. Fortunately, The patient recovered very well and left the hospital after 3 days.

In our study, Hemoglobin drop ranged between 0-1 gm/dL with a mean was 0.3 gm/dL; there was no need for blood transfusion at all. In contrary In another study [13], the mean haemoglobin drop was 1.3 gm/dL, there was intraoperative bleeding in three patients, with only one required blood transfusion.

Similar to our results, Xishuang et al. [8], compared mTURBT, bTURBT and holmium laser-TURBT in 173 patients, they reported that the bTURBT and holmium laser-TURBT arms have fewer intraoperative and postoperative complications, including obturator nerve reflex, bladder perforation, as well as bleeding and postoperative bladder irrigation.

The mean irrigation time in our study is 1.2 hours. Which is comparable to other studies [13,14], where the mean irrigation time was 1.7 and 1.6 hours respectively. The mean catheterization time was 28.3 hours in our study. In other studies, urethral catheter time varies from mean 30.76, 26.5 and 29.9 hours. [7,13,14] Regarding the mean hospital stay, it was 2.3 days in our study which is average between other studies where the mean hospitalization time was 1.5 days [13] and in another study 2.9 days [15].

In the study by Dsouza et al. [15], a trial was performed to compare the safety and efficacy of cTURBT vs Hol-ERBT. The study included 50 patients (27 Conventional-TURBT and 23 HOLeTURBT), they concluded that Hol-eTURBT was superior to Conventional -TURBT with respect to obturator jerk, bladder perforation, irrigation duration, catheterization, hospital stay and rate of recurrence. By comparing findings of our work with that of the previous study, it seems that bladder perforation, obturator nerve reflex, irrigation duration, catheterization, hospital stay and rate of recurrence are relatively less in patients who underwent HOL-eTURBT.

Pathologically, All tumour margins were pathologically examined and proved to be free from any malignant cells. All specimens contained bladder detrusor muscle (100%). This is an important advantage of eTURBT which obviates the need for unnecessary re-TURBTs to get another biopsy for pathological re-evaluation, thus reducing the bother for patients and economic burden. Similar results were obtained in a study by Hashem et al. [15], (detrusor muscle was present in 98% of cases) and in another study by Kramer et al. [7], (detrusor muscle was present in 100% of cases). In

contrary, a lower rate of detrusor muscle presence was found in a study by Maheshwari et al. [13] (detrusor muscle was present in 85% of cases). However, this study was restrospective involving 67 patients who underwent Hol-ERBT and the same study showed that there is increasing rate of detrusor muscle presence with increasing experience of the surgeon. The biopsies performed from tumour base after resection revealed a residual tumour in only 1 of the 4 patients with T2 (0.025%). In Naselli et al. [5] a systematic review of the available literature about eTURBT, a list of 17 original papers was included in the review, the rate of residual disease after reTURBT of the en-bloc resection bed was 0.008% (only 1 case of 119). Nevertheless, overall recurrence rate appears to be similar to cTURBT, about 20% over a twoyear period.

4. LIMITATIONS

First it is time-limited (1-year study), this short period study with subsequent shortage in longterm follow-up didn't allow estimation of the overall recurrence rate in all included patient. One of the drawbacks we encountered in our study, the high cost of laser, and the need for frequent machine maintenance, the need for frequent fiber exchange after every few cases.

5. CONCLUSIONS

Holmium laser transurethral en-bloc TURBT is an effective, feasible, and safe procedure for managing NMIBC, as it preserves the entire lamina propria and detrusor muscle in well-intact specimens, with negligible perioperative complications.

ETHICAL APPROVAL AND CONSENT

An informed written consent was obtained from the patient. The study was done after approval from the Ethical Committee Tanta University Hospitals (IRB=34243/11/20).

COMPETING INTERESTS

Authors have declared that no competing interests exist.

REFERENCES

1. Parkin DM. The global burden of urinary bladder cancer. Scand J Urol Nephrol Suppl. 2008:12-20.

- Ibrahim AS, Khaled HM, Mikhail NN, Baraka H, Kamel H. Cancer incidence in egypt: results of the national populationbased cancer registry program. J Cancer Epidemiol. 2014;2014:437971.
- Babjuk M, Oosterlinck W, Sylvester R, Kaasinen E, Böhle A, Palou-Redorta J, et al. EAU guidelines on non-muscle-invasive urothelial carcinoma of the bladder, the 2011 update. Eur Urol. 2011;59:997-1008.
- 4. Freedman ND, Silverman DT, Hollenbeck AR, Schatzkin A, Abnet CC. Association between smoking and risk of bladder cancer among men and women. Jama. 2011;306:737-45.
- 5. Naselli A, Puppo P. En Bloc Transurethral Resection of Bladder Tumors: A New Standard? J Endourol. 2017;31:20-4.
- Mariappan P, Zachou A, Grigor KM. Detrusor muscle in the first, apparently complete transurethral resection of bladder tumour specimen is a surrogate marker of resection quality, predicts risk of early recurrence, and is dependent on operator experience. Eur Urol. 2010;57: 843-9.
- Kramer MW, Rassweiler JJ, Klein J, Martov A, Baykov N, Lusuardi L, et al. En bloc resection of urothelium carcinoma of the bladder (EBRUC): a European multicenter study to compare safety, efficacy, and outcome of laser and electrical en bloc transurethral resection of bladder tumor. World J Urol. 2015; 33:1937-43.
- 8. Xishuang S, Deyong Y, Xiangyu C, Tao J, Quanlin L, Hongwei G, et al. Comparing the safety and efficiency of conventional monopolar, plasmakinetic, and holmium

laser transurethral resection of primary non-muscle invasive bladder cancer. J Endourol. 2010;24:69-73.

- Teng JF, Wang K, Yin L, Qu FJ, Zhang DX, Cui XG, et al. Holmium laser versus conventional transurethral resection of the bladder tumor. Chin Med J (Engl). 2013;126:1761-5.
- 10. Bhatta KM. Lasers in urology. Lasers Surg Med. 1995;16:312-30.
- 11. Marks AJ, Teichman JM. Lasers in clinical urology: state of the art and new horizons. World J Urol. 2007;25: 227-33.
- Razzaghi MR, Mazloomfard MM, Yavar M, Malekian S, Mousapour P. Holmium LASER in Comparison with Transurethral Resection of the Bladder Tumor for Nonmuscle Invasive Bladder Cancer: Randomized Clinical Trial with 18-month Follow-up. Urol J. 2021;18:460-5.
- Maheshwari PN, Arora AM, Sane MS, Jadhao VG. Safety, feasibility, and quality of holmium laser en-bloc resection of nonmuscle invasive bladder tumors - A single-center experience. Indian J Urol. 2020;36:106-11.
- Hashem A, Mosbah A, El-Tabey NA, Laymon M, Ibrahiem EH, Elhamid MA, et al. Holmium Laser En-bloc Resection Versus Conventional Transurethral Resection of Bladder Tumors for Treatment of Non-muscle-invasive Bladder Cancer: A Randomized Clinical Trial. Eur Urol Focus. 2021;7:1035-43.
- 15. D'Souza N, Verma A. Holmium laser transurethral resection of bladder tumor: Our experience. Urol Ann. 2016; 8:439-43.

© 2022 Habib et al.; This is an Open Access article distributed under the terms of the Creative Commons Attribution License (http://creativecommons.org/licenses/by/4.0), which permits unrestricted use, distribution, and reproduction in any medium, provided the original work is properly cited.

Peer-review history: The peer review history for this paper can be accessed here: https://www.sdiarticle5.com/review-history/94422