

South Asian Research Journal of Natural Products

Volume 6, Issue 3, Page 185-195, 2023; Article no.SARJNP.104779

Effects of *Aloe vera* Gel on the Homeopoietic, Biochemical and Histological Parameters and Bone Marrow of Wistar Rats

Darlington, Akukwu^a, Ugochukwu, Aguwa^{b*}, Catherine, Akukwu^a, Ambrose, Agulanna^b and Obatavwe Ukoba, Izuchukwu, Okonkwo^c

^a David Umahi Federal University of Health Sciences, Uburu, Ebonyi State, Nigeria.
^b Anatomy Department, Nnamdi Azikiwe University, Nnewi Campus, Nigeria.
^c Delta State University Teaching Hospital, Abraka, Nigeria.

Authors' contributions

This work was carried out in collaboration among all authors. All authors read and approved the final manuscript.

Article Information

Open Peer Review History:

This journal follows the Advanced Open Peer Review policy. Identity of the Reviewers, Editor(s) and additional Reviewers, peer review comments, different versions of the manuscript, comments of the editors, etc are available here: <u>https://www.sdiarticle5.com/review-history/104779</u>

Original Research Article

Received: 17/06/2023 Accepted: 21/08/2023 Published: 04/09/2023

ABSTRACT

Aloe vera is well known for its medicinal properties. This plant is one of the richest natural sources of health for human beings. The chemistry of the plant has revealed the presence of more than 200 different biologically active substances. The aloe plant is said to have effect on so many organs including the homeopoietic tissue and organs. This study was conducted to confirm this assertion. A total of 16 male albino rats weighing between 120-150g were grouped into four (4) with 5 rats each (A, B, C & D). Group A to C served as the experimental groups while group D served as the control group, which received food and water only. Group A, B and C received 250mg/kg,

^{*}Corresponding author: Email: usaguwa@gmail.com;

S. Asian Res. J. Nat. Prod., vol. 6, no. 3, pp. 185-195, 2023

500mg/kg, and 750mg/kg of the extract, respectively for 14 days. Group D served as the control was given clean water and normal feed. The rats were then sacrificed under anesthesia and the blood obtained was subjected to the biochemical investigation. The bone marrow through the bone was obtained and preserved in formalin for subsequent histopathological processing examination. Our results show that *Aloe vera* has positive effect (by increasing the count) on the white blood cells, but decreases the Red blood cells count, packed cell volume counts, which may lead to anaemia in prolonged ingestion. *Aloe Vera* decrease red blood cells production, but enhance platelet production, also encourage presence of mild fatty tissues in the bone marrow.

Keywords: Aloe vera; red blood cells; white blood cells; platelets.

1. INTRODUCTION

Aloe vera also called aloe a perennial plant which is native to Africa and common in Madagascar, the Arabian Peninsula, and the islands of Africa [1]. The plant can be separated into two basic product gel and latex. Aloe Vera gel is the leaf pulp or mucilage, a thin clear Jellylike substance obtained from the parenchymal tissue that makes up the inner portion of the leaves [2]. The leaves are thorn-edged, one to two feet long and two to three feet wide with gradually tapering tip point. The leaves are the medicinal part of the plant [1]. The aloe plant is said to have effect on so many organs including the homeopoietic tissue and organs. This study was conducted to confirm this assertion.

Several variations exist of the Aloe plant, but only one variety has a legendry medicinal reputation dating back thousands of vears [3]. Pharmaceutically, it is used as a laxative: the juice is often dried to produce the aloe granules that are brown from exposure to air. The plant or its product is a natural cleaner, powerful in penetrating tissues; relieving pain associated with joints and muscles; bactericidal; virucidal; fungicidal; anti-inflammatory etc. It breaks down and digests dead tissues, and moisturizes tissues [3]. The plant has been traditionally used through the centuries for both internal ingestion as well as for topical purposes. The aloe plant has enjoyed wide use for its enhancement of normal gastro-intestinal functioning. It has been used by many for constipation, inflammatory conditions of the small and large intestines. The plant is also used in the treatment of haemorrhoids, irritable bowel syndrome, arthritis, and colitis. It slows the development of liver cancer; reduce the incidence of tumour and causes tumour regression in induced cancer in mice (Chitrap et al, 1998).

Topically, aloe has demonstrated benefits in the healing of minor cuts, wounds and burns [4]. It is

further used in the cosmetic industries as hydrating agents in lipids, cream, sun lotion, shaving cream, lip balms, healing ointments, soap and face peak. The gel is a mild anesthetic, relieving itching, swelling and pains [5]. Research since the 1930s have shown that the clear gel has a dramatic ability to heal wounds, ulcers and burns by putting a protective coating on the affected areas and speeding up the healing rate. When the leaf is broken, its gel is placed on burns to relieve pain and vent blisters. The action of Aloe vera on surfaces and membranes, rather than solid organs, may account for some of the healing properties of Aloe vera [6,7] (Fulton, 1990). Aloe may reduce inflammation, decrease swelling and reduces, and accelerate wound healing [6]. Aloe has shown biologic antiinflammatory properties over a wide range of animal experiments. The sterols in aloe have strong activities to inhibit acute inflammation, similar to cortisone but without any side effect. Winter [8] reported that aloe vera exerts an effect the cytokine system resulting on in immunomodulation. Patchen et al (1984) has indicated that Aloes has the ability to stimulate macrophages which help to get the immune system sensitive to dangerous microorganisms and tumour cells and assist in their destruction.

It has been documented that taking Aloe vera orally helps mend tissue damaged by cobalt radiation, a typical result of radiation cancer treatments provided by nuclear medicine [9]. Some studies indicate that aloes should not be used during pregnancy. Aloes may have purgative effects. It is a common, but unsubstantiated belief that overdoses of strong purgatives will cause abortions as they tend to cause everything in the body to be expelled. It is also believed to contribute to abnormalities of the fetus if taken orally during the first days of pregnancy. The aim of the study is to experimentally access the effect of aloe vera on the homeopoietic tissue and bone marrow, specifically on the blood cells (Red blood cells,

white blood cells, platelets, differential count) and on haemoglobin concentration and packed cell volume.

The plant is a rich source of many natural healthpromoting substances which are divided into minerals, vitamins. enzymes, sugars, anthroguinones, lignins, saponins and fatty acids. It is rich in all vitamins (vitamin C, vitamin A, vitamin E and the B-vitamins with the exception of vitamin D). Also beta carotene, folic acid and choline are present [10]. Phosphorus, potassium, zinc, manganese, chromium, chloride, copper, iron, calcium, sodium and magnesium are some of the minerals found in Aloe vera. These mineral are essential for the proper functioning of various enzyme system in different metabolic pathways. Aloe vera contains 12 phenolic compounds known as anthraguinones, which are found particularly in the sap.

Blood a connective tissue in fluid form or as a modified connective tissue [11]. The whole blood is slightly heavier and three to four times more viscous than water. The average sized adult has about five litres of blood which constitute about seven percent of the total body weight [12]. Blood is a mixture of cells and the fluid component called plasma in which the cells float in. It also contains other substances like nutrients such as sugar, hormones, clotting agents, and waste products to be flushed out of the body. The formed elements constitute approximately 45% of the total blood volume (the hematocrit) and the plasma accounts for the remaining 55% [12]. The Red blood cells make up 40-45 percent of blood volume. And they give blood its characteristic colour. They are flattened. biconcave disc, about 7micrometre in diameter and 2.2micrometre thick. Their unique shape relates to their function of transporting oxygen and providing an increased surface area through which gas can diffuse. Also, they can change remarkably as the cells squeeze through the capillaries [12]. The erythrocytes lack nucleus and mitochondria (they get energy from anerobic respiration).

Leukocytes differ from the erythrocytes in several ways. Leukocytes have nuclei and mitochondria and can move in an amoeboid fashion (diapedesis). Because of amoeboid ability, leukocytes can squeeze through pores in capillary walls and get to a site of infection, whereas erythrocytes usually remain confined within blood vessels. The movement of leukocytes through capillary walls is called

diapedesis. Leukocytes. which are almost invisible under the microscope unless they are stained, are classified according to their stained appearance [11]. Platelets or thrombocytes are the smallest of the formed elements and are fragments of large actually cells called megakaryocytes, which are found in the bone marrow. Platelets are round, oval, or irregular disc about 3µm in diameter. It is anucleated, like leukocytes, are capable of amoeboid movement. The number of platelet in each microliter of blood is normally about 250000 to 500000. The life span of platelets is about 10 days [12,11]. The platelets help blood clot.

Blood cells are constantly formed through a process called haematopoiesis. In embryonic life, blood cells are first formed in relation to mesenchymal cells surrounding the volk sac. After the second month of intrauterine life blood formation starts in the liver; later in the spleen, and later in the bone marrow. In postnatal life, blood formation is confined to bone marrow and lymphoid tissues. However, under conditions in which the bone marrow is unable to meet normal requirements, blood cell formation may start in the liver and spleen; this is referred to as extramedulary haemopoiesis. The haemopoietic stem cells that are present only in the bone marrow give rise to all blood cells other than lymphocytes. The lymphopoietic stem cells that are present in both bone marrow and lymphoid tissues give rise to lymphocytes [11]. The earliest cells that can be distinguished under a microscope are the erythroblast (which became ervthrocvtes). mveloblasts (which become leukocytes), lvmphoblast aranular (which become lymphocytes) and monoblast (which form monocytes). Bone marrow is the tissue comprising the center of large bones. It is also referred to as the flexible tissue found in the hollow interior of bones. It is termed as a haematopoietic tissue in which new blood cells are formed [13]. In adults, marrow in large bones produces new blood cells. It constitutes four percent of the total body weight, which is approximately 2.6kg in adult [14]. Not all bones have bone marrow. The wall of the marrow cavity is lined with endosteum. The bone marrow which is highly vascular fixes the marrow cavity and the spaces of spongy bone. The bone marrow has a stroma known as the stroma of the bone marrow which all the tissues are not directly involved in the primary function of hematopoiesis. But still indirectly the stroma is involved in haematopoiesis. since it provides the haematopoietic microenvironment that facilitates

haematopoiesis by the parenchymal cells. For instance, they generate colony stimulating factors, affecting haematopoiesis. The cells that constitute the bone marrow stroma are fibroblast, affecting haematopoiesis. The cells that constitute the bone marrow stroma are fibroblast, macrophages, adipocytes, osteoblasts and blood vessels or sinusoids. Macrophages contribute especially to red blood cell production. They deliver iron for haemoglobin-production [15].

There are two types of bone marrow: Red marrow consisting mainly of myeloid tissue and yellow marrow consisting mainly of fat cells. The red marrow occupies end of the bones, they contain blood vessels and numerous masses of blood forming cells; haemopoietic tissue [11]. Red blood cell, platelets and most white blood cells arise in red marrow. Red marrow is found mainly in flat bones, such as the hip bone, clavicle, skull, ribs, vertebrae and scapular and in cancellous (spongy) materials at the proximal ends of long bones like femur and humerus [13,14].

2. MATERIALS AND METHODS

2.1 Materials

Materials used for this study include triple beam balance, 5ml syringe, dissecting set, rubber bowl, sample bottles, hand gloves, microscope. gavage. RBC pipette, counting chamber, Hayem's diluting fluid or RBC diluting fluid, sterile disposable lancet, cover slips, WBC pipette, WBC diluting fluid, dry clean glass slides, Leishmans stain, distilled water, ceder wood oil, heparinized capillary tubes, plastin, haematocrit, centrifuge, razor blade. Haemocytometer, platelet diluting fluid, haematoxylin and eosin other solvents, rat cages, stain. rotarv microtome, Mounting medium, and fluoride oxylate container (anticoagulant).

2.2 Methods

2.2.1 Plant materials

Aloe vera gel containing 100% aloe vera juice was used for this experiment (a product of forever living products Jos, manufactured under U.S patent number 4446131 & 44465629 and distributed by forever living products 7501 East Mc Cormick PKWY Scottsdale, AZ 85258 U.S.A.

2.2.2 Experimental animal

This study was carried out in the Department of Human Anatomy, Nnamdi Azikiwe University

Nigeria, Total of 16 male albino rats weighing between 120-150g were obtained from the animal house, department of Human Anatomy, Nnamdi Azikiwe University, Nnewi Campus, The rats were grouped into four (4) groups of A, B, C & D. Group A to C served as the experimental groups while group D served as the control group, which received food and water only. Group A, B and C were administered 250mg/kg, 500mg/kg, and 750mg/kg of the extract, respectively for 14 days. Group D served as the control was given clean water and normal feed. The rats were then sacrificed under anesthesia and the blood obtained was subjected to the biochemical investigation. The bone marrow through the bone was obtained and preserved in histopathological formalin for subsequent processing examination.

Blood samples were obtained from the rat tail by cutting the tip. Caution was taken in obtaining the blood samples. After the tail was cut, the first drop of blood was discarded as this contained tissue fluid. Blood samples of the rats were all analyzed and the parameters were recorded before the experiment began, so as to get the standard count of all the parameters. During the experiment, the blood parameters were taken weekly for the period of two weeks. The blood parameters that were analyzed were red blood cells count, white blood cells count, differential leucocytes count, hemoglobin estimation. estimation of packed cell volume, and platelet count. The aloe vera was administered orally using the intubation method.

2.3 Biochemical Analysis

Blood collected from the animals by transection of the jugular veins were put into fluoride oxalate container and centrifuged at a rate of 1200 revolutions per minutes (rpm) for 10 minutes. The clear serum obtained was analyzed for blood glucose, serum total calcium, serum inorganic phosphotase, alkaline phosphatase. Using radox laboratory kits at the Department of biochemistry, Nnamdi Azikiwe University Nnewi.

2.4 Histological Analysis

The bone marrow was obtained through bone which was carefully dissected out and fixed in formalin, embedded in paraffin wax and sectioned at 5μ m. Sections were stained with hematoxylin and eosin and mounted in canada balsam. Light microcopic examination of the

sections was then carried out and micrographs taken using.

2.5 Statistical Analysis

Numeric data obtained from the study were expressed as the Mean \pm standard error of mean (SEM). Statistical analysis was done by One way analysis of variance (ANOVA) and means compared using Duncan's multiple range analysis (Sokaw and Rolf, 1969). Differences among means of control and treated groups were determined using statistical package for social sciences (SPSS) version 23. A probability level of less than 5% (P< 0.05) was considered significant.

3. RESULTS

3.1 Sub Acute Toxicity

Treatment of rats with various doses of the aloe vera showed various effects. The Red blood cell counts of rats treated with aloe vera were observed to significantly (p<0.001) decrease during the first seven days of treatment. The mean decreased value at day seven of treatments were 4.46 \pm 0.22, 3.52 \pm 0.26 and 3.17 \pm 0.20 for groups treated with 250, 500 and 750mgkg-1 of aloe vera respectively. However, from day 14 of treatment, the RBC counts decreased until the termination of the administration The mean RBC counts of the control group at day zero (o) was 4-98 \pm 0. 28 x 10⁶/mm³ and at day 14 of treatment it was 5.24 \pm 0.11x 10⁶mm³ (Table 1).

The white blood cells counts of various groups of rats treated with the aloe vera is shown in Table 2. The results shows that there was significantly (P<0.001) increase in WBC in the first seven days of treatment. However, the white blood cells continue to increase significantly (P<0.001) to the 14th day of treatment (Table 2). The observed leucocytosis was pronounced in the groups treated with the different doses of the aloe vera i.e. 250,500 and 750mgkg⁻¹ of the aloe vera doses.

Table 1	Effect of	aloe vera on	red blood	cell in Wi	star albino rats
					Stal alvillo lats

Parameter	Treatment in days						
	Dose (mgkg ⁻¹)	No. Of rats	Day 0	7	14		
RBC	Control	5	4.98±0.28	5.28±0.18	5.24±0.11		
(X10 ⁶ /mm ³)	250	5	5.11±0.17	4.46±0.22*	3.95±0.15*		
	500	5	4.98±0.08	3.52±0.26*	3.11±0.01*		
	750	5	5.02±0.08	3.17±0.20*	2.98±0.07*		

*P<0.05 Significant decrease compared to control

Table 2. Effect of aloe vera on white blood cell in wistar albino rate	Table 2. E	ffect of alo	e <i>vera</i> on whit	e blood cell in	n wistar albino rats
--	------------	--------------	-----------------------	-----------------	----------------------

Parameter			Treatment in d	lays	
	Dose (mgkg ⁻¹)	No. Of rats	Day 0	7	14
WBC	Control	5	16.52±0.52	8.88±0.30	8.93±0.36
	250	5	16.40±0.68	18.40±0.49*	20.50±0.58*
(X10 ³ /mm ³)	500	5	16.12±0.64	19.06±0.70*	21.86±0.57*
,	750	5	16.08±0.73	22.56±1.40*	25.60±1.51*

Mean ± SD, n=5

*P<0.05 Significant decrease compared to control

Table 3. Effect of aloe vera on packed cell volume in Wistar albino rats

Parameter	Treatment in days						
	Dose (mgkg ⁻¹)	No. Of rats	Day 0	7	14		
	Control	5	47.40±1.82	46.20±1.30	46.60±1.14		
PCV	250	5	45.80±1.30	43.00±1.23*	40.20±0.84*		
(%)	500	5	46.20±1.30	40.60±1.14*	39.20±0.84*		
	750	5	47.00±1.00	39.20±0.84*	39.20±1.64*		

Mean ± SD, n=5

*P<0.05 Significant decrease compared to control

The administration of aloe vera decreased the packed cell volume (PCV) values of the treated rats in the first seven days of treatment (Table 3). The packed cell volume values of treated rats however, decreased from day 14 of treatment. The mean packed cell volume values were 40.20 ± 0.84 , 39.20 ± 0.84 and $39.20\pm1.64\%$ in the groups treated respectively at 250, 500 and 750mgkg⁻¹ aloe vera doses. The packed cell volume of the control ranged throughout the period of study.

The mean haemoglobin concentration (Hb) (Table 4) increased (p<0.001) from the pretreatment values of 9.04 ± 0.15 , 10.30 ± 0.35 and 13.16 ± 0.41 gldl respectively in groups treated with 250,500 and 750mgkg⁻¹ of the aloe vera to 9.62 ± 0.30 , 10.14 ± 0.09 , and 13.30 ± 0.41 g/dl at day 14 of treatment. The mean haemoglobin values of the control group ranged from 10.3 ± 1.06 to 9.12 ± 0.21 gldl.

The platelets count of the various groups of rats treated with the aloe vera is shown in Table 5. The result shows that there was significant (p <0.001) increase in platelets count from day seven to 14^{th} day of treatment. The observed thrombopoiesis was more pronounced in all the groups treated with various doses. While the platelets of the control ranged throughout the period of study.

The differential leucocytes count DLC of the various groups of rats treated with aloe vera were shown in Tables 6-9. Table (6) shows in the mean values of neutrophils. There was significant decreases (p<0.001) in neutrophils. The mean values were 32.0 ± 1.23 , 29.8 ± 1.48 and $30.6 \pm 1.34\%$ in groups treated with 250,500 and 750mgkg⁻¹ at day seven of treatment. The observed decrease at day 14 of treatment was 31.0 ± 1.00 , 31.0 ± 1.41 and $30.6 \pm 0.89\%$ (Table 6).

Table 4. Effect of Aloe Vera on haemoglobin concentration (Hb) in Wister albino rats

Parameter	Treatment in days							
	Dose (mgkg ⁻¹)	No. Of Rats	Day 0	7	14			
	Control	5	10.38±1.06	8.30±0.45	9.12±0.21			
Hb	250	5	10.86±0.39	9.04±0.15*	9.62±0.30*			
(g/dl)	500	5	10.60±0.61	10.30±0.35*	10.14±0.09*			
	750	5	10.52±0.36	13.16±0.41*	13.30±0.41*			

Mean ± SD, n=5

*P<0.05 Significant increase compared to control

Parameter	Treatment in days					
	Dose (mgkg ⁻¹)	No. Of rats	Day 0	7	14	
	Control	5	163.0±6.71	161.0±10.84	155.0±3.54	
Platelets	250	5	159.7±9.38	186.0±4.18*	203.0±8.37*	
(X10 ³ /mm ³)	500	5	156.0±9.62	208.0±0.84*	238.2±5.81*	
· · · ·	750	5	162.0±8.37	240.0±1.23*	262.0±9.75*	

Table 5. Effect of aloe vera on platelets count in Wistar albino rats

Mean ± SD, n=5

*P<0.05 Significant decrease compared to control

Table 6. Effect of aloe vera on neutrophils in Wistar albino rats

Parameter		٦	Freatment in da	ays	
	Dose (mgkg ⁻¹)	No. Of rats	Day 0	7	14
	Control	5	31.0±1.00	36.6±1.52	36.0±1.41
Neutrophils (%)	250	5	31.0±1.14	32.0±1.23*	31.0±1.00*
,	500	5	30.4±1.14	29.8±1.48*	31.0±1.41*
	750	5	30.6±1.34	30.6±1.34*	30.6±0.89*

Mean ± SD, n=5

*P<0.05 Significant decrease compared to control

Akukwu et al.; S. Asian Res. J. Nat. Prod., vol. 6, no. 3, pp. 185-195, 2023; Article no.SARJNP.104779

Parameter		n days			
	Dose (mgkg ⁻¹)	No. Of rats	Day 0	7	14
	Control	5	10.4±1.14	10.60±0.89	10.20±0.84
Monocytes	250	5	9.40±1.52	9.80±0.45	9.20±1.30
(%)	500	5	9.60±0.89	10.6±0.89	10.00±0.00
	750	5	10.0±1.41	9.40±1.52	9.40±0.89

Table 7. Effect of aloe vera on monocytes in Wistar albino rats

Mean \pm SD, n=5

*P<0.05 Significant decrease compared to control

Table 8. Effect of aloe vera on eosinophils in Wistar albino rats

Parameter		1	reatment in day	S	
	Dose (mgkg ⁻¹)	No. Of rats	Day 0	7	14
	Control	5	9.20±0.45	9.00±1.00	9.80±1.10
Eosinophils	250	5	9.80±0.84	7.80±1.30	9.60±1.14
(%)	500	5	9.80±0.84	9.00±1.87	8.60±1.14
· · ·	750	5	9.20±0.84	9.40±0.55	9.20±0.84

Mean ± SD, n=5

*P<0.05 Significant decrease compared to control

Table 9. Effect of aloe vera on lymphocytes in Wistar albino rats

Parameter		Tre	eatment in days	i	
	Dose (mgkg ⁻¹)	No. Of rats	Day 0	7	14
	Control	5	49.80±0.84	52.80±2.78	54.00±1.00
Lymphocytes (%)	250	5	49.80±1.48	50.40±0.55	50.00±0.71*
	500	5	49.80±0.84	50.60±0.55	50.40±0.55*
	750	5	49.60±0.55	50.60±1.52	50.80±0.84*

Mean ± SD, n=5

*P<0.05 Significant decrease compared to control

Table 10. Effect of aloe vera on some serum biochemistry in Wistar albino rats

Dose (mgkg ⁻¹)	Parameters					
	Ca ²⁺ (Mmol/L)	Inorg. Phos. (Mmol/L)	Alk. Phos. (IU/L)	Glucose (Mmol/L)		
Control	0.98±0.08	3.58±0.13	60.00±12.35	2.48±0.19		
250	1.14±0.27	3.64±0.09	68.20±3.03	2.20±0.10		
500	0.92±0.08	3.60±0.19	59.60±1.14	2.24±0.21		
750	0.82±0.16	3.58±0.19	55.20±7.26	2.38±0.08		

Mean ± SD, n=5

*P<0.05 Significant decrease compared to control

The mean values of monocytes showed no significant changes. The results were shown in Table 7. The eosinophil values of rats treated with aloe vera at various doses of treatment showed no significant changes in mean value (Table 8).

The mean lymphocytes count (Table 9) decrease from the pretreatment values of 49.89 ± 1.48 , 49.80 ± 0.84 and $49.60\pm 0.55\%$, respectively in groups treated with 250, 500 and 750mgkg⁻¹ of

the aloe vera to 50.00 ± 0.71 , 50.40 ± 0.55 and $50.80\pm 0.84\%$ at day 14 of treatment (Table 9). The mean lymphocytes of the control group ranged from 49.80 ± 0.84 to $54.00\pm 1.00\%$.

The effects of aloe vera on some serum biochemistry (Calcium, inorganic phosphorus, alkaline phosphatase and glucose) shows no significant changes in all the various doses administered. The mean values were shown in Table (10).

Akukwu et al.; S. Asian Res. J. Nat. Prod., vol. 6, no. 3, pp. 185-195, 2023; Article no.SARJNP.104779

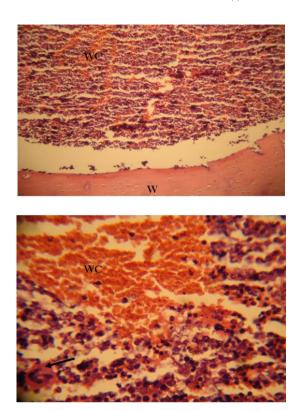

Fig. 1. A&B: Photomicrograph of control rat bone marrow showing numerous haemapoietic erythroid series (WC), bone (W) and megakarycytes (arrow) H&E Ax100& Bx400

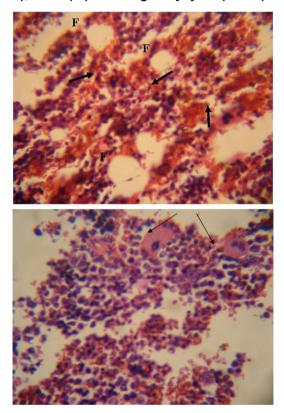

Fig. 2. A&B: Photomicrograph of rat bone marrow treated with 250mgkg⁻¹ of extract showing fatty tissues (F), reduced erythroids cell series, megakaryocytes (arrows) H & E x400

Akukwu et al.; S. Asian Res. J. Nat. Prod., vol. 6, no. 3, pp. 185-195, 2023; Article no.SARJNP.104779

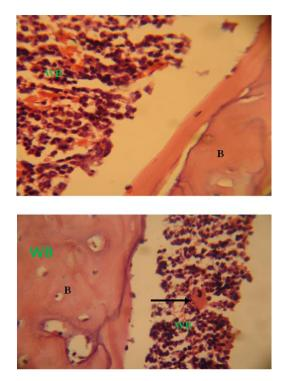

Fig. 3. A&B: Photomicrograph of rat bone marrow treated with 500mgkg⁻¹ of extract showing mild lymphocytic leukaemia (green WB), bone (B) and megakaryocytes (arrow) H & E x400

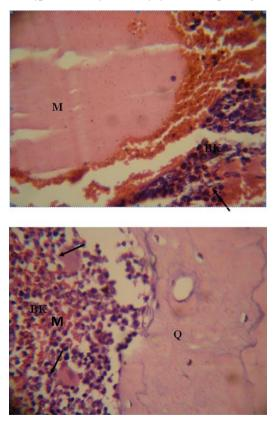

Fig. 4. A&B: Photomicrograph of rat bone marrow treated with 750mgkg⁻¹ of extract showing a large area of edema (M), reduced erythroids series (BK), bone cement layer (Q) and moderate plasma cells (arrows) H & E x400

3.2 Histopathology

The bone marrow of rats treated with 250 mgkg⁻¹ of the aloe vera showed mold fatty changes, reduced erythroid series (Fig. 2). Treatment of rats with 500mgkg⁻¹ body weight of the aloe vera resulted in lymphocytic leukaemia (Fig. 3). Rats treated with 750mgkg⁻¹ body weight showed severe oedematous, reduced erythroid series and moderate plasma cells in the bone marrow (Fig. 4). The bone marrow of the control group showed normal haematopoietic cells, numerous red cells and mega karyocytes (Fig. 1).

4. DISCUSSION AND CONCLUSION

4.1 Discussion

Most effects of medicinal plants are mainly due to their chemical composition. The chemical analysis of the aloe vera showed that it contains Barbaloins and Nataloins [1].

The experimental groups, showed decrease in RBC count, (2.98-5.11 cells/mm³) compared to the base line values of RBC count in the groups ranged from 4.5-5.5 cells/mm³ in males and 4-0-5m cells/mm³ in females, throughout the period of experiment (14 days) after each day of administration of aloe vera at varying doses of 250mg/kg, 500 mg/kg and 750mg/kg. This is statistically significant (p<0.001). The base line values obtained in this study is in agreement with a study carried out by Ajabnoor [17] and Persson et al [18] in white albino rats and Africa giant rats respectively which range from 4.5-6.5m cells/mm³ in M and 4.0-5.0m cells/mm³ in F. This decrease is because it was observed that aloe vera stimulate bone marrow to produce abnormal circulation of red blood cells in the system. The study also decreases in the packed cell volume (PCV) (39.20-45.80) % values which are statistically significant (p<0.001). This decrease was observed in the experimental group at all the doses of aloe vera 250,500, and 750mg/kg. The decrease was however more pronounced in group II (40.60 and 39.20) after the experiment, it is statistically significant (p<0.001).

The general increase in white blood cell values recorded in this study could be attributed to the fact that when aloe vera was administered to rats, their body immune system related as if the substance was indeed a foreign body and accordingly produced more white blood cells whose activity are phagocytic in the study. Also this study showed that aloe vera increases or enhances the production of platelets which showed statistically significant increase, this when aggregate to the sites of injury together with the platelet derived growth factor (PDGF), helps in increasing the rate of wound healing [6,11].

Furthermore it was also noticed, that the differential counts showed high number of lymphocytes than neutrophils, this is in agreement with the findings of Ogunranti [16] who observed that African have higher lymphocytes than neutrophils count, this is due to low cholesterol level in Africans. monocytes and eosinophils showed no significant increase or change in the study. Previous studies have shown that monocytes remain only for 24hours at most within the blood vessels after which they migrate into the body tissue to form what is called macrophage [12,11].

The bone marrow is the production sites of blood cells. In this study. observing the photomicrograph of rat bone marrow treated with 250mgkg⁻¹ of extract (aloe vera) showed fatty tissues. reduced erythroid series and megakaryocytes, the photomicrograph of bone marrow treated with 500mgkg⁻¹ showed mild lymphocytic leukaemia and megakaryocytes while that of 750mg kg⁻¹ showed a large area of edema and moderate plasma cells, the control group should normal histomorphology of the bone marrow.

4.2 Conclusion

In conclusion, Aloe vera has positive effect (by increasing the count)on the white blood cells, but decreases the Red blood cells count, packed cell volume counts, which may lead to anaemia in prolong term of ingestion. Aloe Vera stimulates the bone marrow to produce abnormal Red blood cells, but enhance platelet production, also encourage presence of mild fatty tissues in the bone marrow.

5. RECOMMENDATION

However, this study is not exhaustive on the effect of aloe vera to the bone marrow and blood parameters; its therefore recommended that further studies on increased doses should be carried out including studies of aloe vera on the spleen.

ETHICAL APPROVAL

Animal Ethic committee approval has been taken to carry out this study.

COMPETING INTERESTS

Authors have declared that no competing interests exist.

REFERENCES

- 1. SB 3. Com, Springboard. The Nutrition Note book; 2004.
- 2. Tyler V. The Honest Herbal: A sensitive guide to the use of Herbs and related Remedies, third edition. Binghamton, NY: Pharmaceutical products press; 1993.
- 3. Nature's choice Aloe vera on line catalog; 1998.
- Visuthikosol V. Choucheun B, et al. Effect of aloe vera to healing of burn wound: A clinical and Histologic study. J Med Association Thailand. 1995; 78:403-9.
- 5. Danhol, Aloe vera effects anesthetic relief itching swelling and pains; 1980.
- Davis RH, Leitner MG, Russo JM, Byre ME. Wound healing. Oral and topical activities of aloe vera. Journal of the American Podiatric Medical Association. 1989;79:559-562.
- Heager JP. Beneficial effect of Aloe on wound healing in excision. Wound healing model. Journal of Complementary Medicine. 1996;271-277.
- Winters WD. Immuno reactive. Lectins in leaf gel from aloe barbadenis miller, Phytotherapy Research; 1993.
- 9. Richardson J, Smith JE, Mc Intyre M, Thomas R, Pukington K. Aloe vera for preventing radiation induced skin

reactions; a systemic literature review. Clin oncol (R. Coll Radiol). 2005;17(6):478-84. PMID 16149293,

Available:http://www.ncbi.nlm

- 10. David Rober. Aloe Vera; A scientific approach. Ventage Press Inc; 1997.
- Indebir Singh. Textbook of human histology with colour atlas, fourth edition. Jaypee Brothers; Medical Publishers (p) Ltd. 2002;70-86.
- 12. Arthur C Guyton, John E Hall. Textbook of medical physiology, tenth edition, W.B. saunders company, A Harcourt Health Sciences Company, 2000;382-391,392-400.
- Keith L Moore, Arthur F Dalley (II). Clinically Oriented Anatomy, fifth edition. Lippincott Williams and Wilkins, A Wolters Kluwer Company. 2006;22 and 78.
- 14. Leif Jansson. Semester for Medical Lectures at Uppsala University; 2008.
- Rephael Rubin, David S Strayer. Rubin's Pathology. Clinicopathologic foundations of medicine. Lippincott Williams and wilkins. 2008;2007;90. ISBN 0781795168
- 16. Ogunranti JO. Non-genetic leuko-Neutro-Penias related to dietary cholesterol. Acta Haematological. 1994;92:61-65.
- Ajabnoor MA. Effect of aloes on blood glucose levels in normal and alloxan diabetic mice. Journal of ethnopharmacology. 1990;28:215-220.
- 18. Persson CG, et al. Epithelium, microcirculation and eosinophils. New aspects of the allergic airway in vivo. Allergy. 1997;52:241.

© 2023 Akukwu et al.; This is an Open Access article distributed under the terms of the Creative Commons Attribution License (http://creativecommons.org/licenses/by/4.0), which permits unrestricted use, distribution, and reproduction in any medium, provided the original work is properly cited.

Peer-review history: The peer review history for this paper can be accessed here: https://www.sdiarticle5.com/review-history/104779